해부 · 생물인류학 제 39 권 제 3 호
Anat Biol Anthropol Vol. 39, No. 3 (2026) pp. 315~320
https://doi.org/10.11637/aba.2026.39.3.315

Check for updates

Short Communication

Did Vesalius Humanize the Skeleton? Anatomy and the Transformation of Memento Mori

Kun Hwang[1,2]

[1]*Department of Plastic Surgery, Armed Forces Capital Hospital*
[2]*Department of Anatomy, College of Medicine, Ewha Womans University*

Abstract : The medieval European *memento mori* tradition employed skeletal imagery primarily as a moral and theological reminder of the inevitability of death. In *danse macabre* cycles and *transi tombs*, skeletons and decomposing cadavers symbolized universal mortality, divine judgment, and the transience of worldly status. These representations frequently prioritized allegorical meaning over anatomical accuracy, often displaying simplified articulation, distorted proportions, and biomechanically implausible structures. During the Renaissance, however, the growth of human dissection and observational anatomy gradually transformed the visual representation of the skeleton. This transformation culminated in De humani corporis fabrica by Andreas Vesalius, whose anatomical illustrations demonstrated unprecedented osteological coherence, realistic articulation, and individualized skeletal presence. This essay examines the transition from medieval death allegory to Renaissance anatomical representation through selected examples of *danse macabre* imagery, *transi tombs*, Renaissance artistic anatomy, and Vesalian woodcuts. It argues that Renaissance anatomy did not abolish the *memento mori* tradition but transformed it by humanizing the skeleton through empirical observation. Whereas medieval skeletal imagery emphasized bodily dissolution and anonymous mortality, Vesalian anatomy presented the skeleton as an anatomically structured and individualized human form. This shift reflected a broader epistemological transition from symbolic interpretations of death toward observational understanding of the body and fundamentally altered the visual culture of mortality in early modern Europe.

Keywords : Anatomy, History of medicine, Dissection, Skeleton, Osteology

INTRODUCTION

During the Renaissance, dissection and direct observation acquired increasing importance within medical and artistic practices. This development did not simply replace earlier forms of knowledge, but contributed to a new integration of textual authority, empirical investigation, artistic representation, and anatomical demonstration.

Late medieval European visual culture was profoundly shaped by death. Recurrent plague epidemics, famine, warfare, and high mortality made bodily decay a familiar social reality [1-3]. Within this context emerged the *memento mori*

This work was supported by the Korean Military Medical Research Project funded by the ROK Ministry of National Defense (ROK-MND-2024-KMMRP-006).
The author(s) agree to abide by the good publication practice guideline for medical journals.
The author(s) declare that there are no conflicts of interest.
Received: July 28, 2026; **Revised:** September 3, 2026; **Accepted:** September 23, 2026
Correspondence to: Kun Hwang (Department of Plastic Surgery, Armed Forces Capital Hospital, 81 Saemaeul-ro 177beon-gil, Bundang-gu, Seongnam-City, Gyeonggi-do 13574, Republic of Korea and Department of Anatomy, College of Medicine, Ewha Womans University, 260 Gonghang-daero, Gangseo-gu, Seoul, 07804, Republic of Korea)
E-mail: jokerhg@naver.com

www.kci.go.kr
© 2026 Korean Association of Physical Anthropologists
This is an Open Access article distributed under the terms of the Creative Commons Attribution Non-Commercial License (http://creativecommons.org/ licenses/by-nc/3.0) which permits unrestricted non-commercial use, distribution, and reproduction in any medium, provided the original work is properly cited.
ISSN 2671-566X (Online)

tradition, which reminded viewers of the inevitability of death and the transience of earthly status [1]. Among its most recognizable expressions were the *danse macabre* cycles, in which skeletons or decomposing cadavers led individuals of every social class toward death, and the *transi tombs*, funerary monuments depicting noble patrons as putrefying corpses rather than idealized bodies [4-6].

These skeletal representations were primarily moral and theological rather than anatomical [2,7]. Medieval artists emphasized bodily dissolution, spiritual warning, and social equality before death. Consequently, many skeletal figures displayed inconsistent proportions, simplified articulation, and anatomically implausible structures. The skeleton functioned less as an osteological entity than as an iconographic symbol of mortality.

The Renaissance transformed this visual tradition. Increasing interest in direct observation, human dissection, and anatomical investigation gradually altered the representation of the human body [8-10]. The publication of De humani corporis fabrica by Andreas Vesalius in 1543 marked a decisive moment in this transformation [11,12]. Vesalius' anatomical woodcuts presented skeletons with unprecedented structural coherence, biomechanical plausibility, and individualized presence [13].

In this essay, "humanization of the skeleton" does not imply portrait-like individuality or anatomical perfection. Rather, it refers to the increasing presentation of the skeleton as a structurally coherent, spatially situated, physically capable, and person-like human presence. Anatomical observation, biomechanical plausibility, expressive posture, and the enduring symbolic function of mortality may coexist within this process.

This essay argues that Renaissance anatomy did not abolish the *memento mori* tradition but transformed it. Medieval skeletal imagery emphasized death as universal moral allegory, whereas Vesalian anatomy humanized the skeleton through empirical observation, converting it from a symbolic emblem of mortality into an anatomically individualized human structure.

MEDIEVAL SKELETONS: ALLEGORY OVER ANATOMY

The medieval *danse macabre* emerged in the aftermath of the Black Death and spread widely across Europe during the fifteenth century [1,5]. Murals, manuscripts, and woodcuts depicted skeletal figures summoning emperors, bishops, merchants, peasants, and children into a universal dance of death [5,14]. The central message was theological and moral: death spared no social rank [2].

These images prioritized symbolic communication over anatomical precision [7]. Rib cages were frequently distorted, vertebral columns simplified, and limb proportions inconsistent. Many skeletal figures displayed impossible joint relationships or unstable postures incompatible with actual human biomechanics. In numerous examples, Death appeared not as a true skeleton but as a partially decomposed cadaver with leathery skin and exposed bone [15].

Such imagery reflected the medieval preoccupation with bodily corruption rather than skeletal structure [1]. The cadaver represented the moral consequences of mortality and the inevitability of divine judgment. Accordingly, the body was shown in stages of decomposition rather than in anatomically coherent form.

The *transi tomb* tradition similarly emphasized putrefaction [4,6]. Unlike idealized effigies of earlier medieval monuments, *transi tombs* depicted the deceased with exposed ribs, sunken abdomens, skeletal faces, and decaying flesh [4]. These monuments were not intended as anatomical studies. Rather, they functioned as visual meditations on mortality, humility, and the instability of worldly beauty and power (Fig. 1A and 1B).

TRANSITIONAL DEVELOPMENTS IN RENAISSANCE REPRESENTATION

During the fifteenth and early sixteenth centuries, Renaissance artists increasingly pursued direct observation of the human body [8,10]. Human dissection, previously limited in scope, became progressively incorporated into medical education and artistic practice [9,10]. This shift altered the visual language of skeletal representation.

Leonardo da Vinci produced anatomical drawings demonstrating unprecedented attention to skeletal proportion, articulation, and muscular attachment [8,16]. Although many of Leonardo's anatomical studies remained unpublished during his lifetime, they reflected the broader Renaissance movement toward observational anatomy.

Hans Holbein the Younger occupied an especially important transitional position between medieval death allegory and Renaissance anatomical realism [14].

In Holbein's *Dance of Death* woodcuts, skeletons retained

www.kci.go.kr



Fig. 1. Evolution of skeletal representation from the Late Middle Ages to the Renaissance. (A) Medieval *danse macabre* mural depicting skeletal figures leading members of different social classes toward death. Skeletal representation is symbolic and anatomically simplified, emphasizing moral allegory rather than osteological accuracy. (B) Late medieval *transi tomb* demonstrating cadaveric decomposition and bodily corruption as visual reminders of mortality and the transience of earthly status. (C) Hans Holbein the Younger, Dance of Death: The Physician, showing increasingly articulated and biomechanically plausible skeletal movement while preserving the moral function of medieval death imagery. (D) Andreas Vesalius, skeletal illustration from De humani corporis fabrica demonstrating coherent skeletal proportion, realistic articulation, and individualized anatomical presence. Together, panels A~D illustrate the transition from symbolic medieval representations of death toward observational and osteological realism during the Renaissance.

their moral and allegorical roles, yet their movements became increasingly plausible and anatomically informed [15]. Limb articulation, posture, and bodily proportion demonstrated greater observational accuracy than earlier medieval examples. Death no longer appeared solely as a grotesque emblem but as an active skeletal presence interacting dynamically with the living (Fig. 1C).

This transitional phase reflected a broader intellectual transformation. Medieval death imagery emphasized bodily dissolution and divine judgment, whereas Renaissance representation increasingly emphasized bodily organization and structural coherence [8,10]. Rather than replacing allegory with observation, Renaissance anatomical representation increasingly reshaped and complemented existing allegorical traditions. The skeleton continued to signify mortality, but it could now also appear as a physically coherent body whose structure, movement, and spatial presence invited anatomical as well as moral reflection.

VESALIUS AND THE HUMANIZATION OF THE SKELETON

The publication of the *Fabrica* in 1543 transformed both anatomical science and the visual culture of the human body [10,12]. Vesalius' skeletal illustrations differed fundamentally from earlier medieval representations (Fig. 1D).

The Vesalian skeletons displayed coherent skeletal proportions, realistic articulation, biomechanically plausible posture, and carefully observed craniofacial structure [13].

www.kci.go.kr

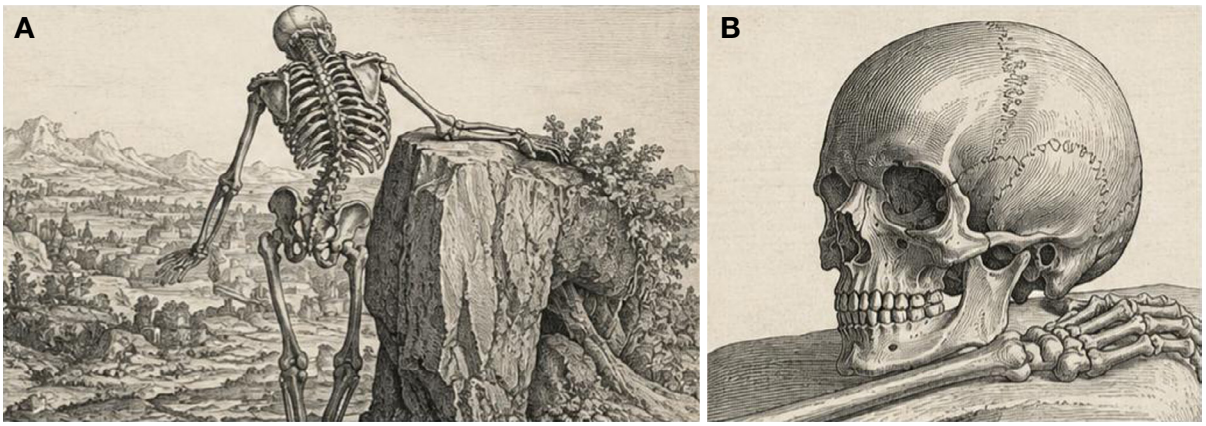


Fig. 2. Vesalian skeletal representation: anatomical coherence and individualized presence. (A) Standing skeleton from De humani corporis fabrica demonstrating realistic posture, proportional limb relationships, and biomechanically plausible articulation within a naturalistic landscape setting. (B) Vesalian skull illustration showing increased craniofacial accuracy, including orbital depth, mandibular contour, dental relationships, and cranial proportion.

Unlike medieval *danse macabre* skeletons, they stood convincingly within space and appeared capable of actual movement. The rib cage, pelvis, vertebral column, and limb relationships demonstrated systematic osteological understanding [11].

In the Vesalian standing skeleton, the vertebral column, rib cage, pelvis, and long bones are presented as an interconnected structural system. The articulation of the shoulder and hip, the proportional relationship of the limbs to the trunk, and the distribution of weight through the lower limbs allow the skeleton to appear not merely as a collection of bones but as a body capable of occupying space and maintaining posture. This structural coherence contributes to its person-like presence.

Equally significant was their emotional and theatrical character. Vesalius' skeletons did not merely signify death; they appeared contemplative, melancholic, and individualized [17]. Some gesture toward the viewer, while others stand in reflective poses within landscapes. These figures resemble actors or philosophers rather than anonymous cadavers [18].

The Vesalian skeleton is not individualized in the sense of being a portrait of a specific person. Rather, it possesses an individuated visual presence: its articulated structure, posture, and spatial placement make it appear as a particular human body rather than as an abstract emblem of death.

In this sense, Vesalian anatomy humanized the skeleton. The skeleton ceased to function solely as an abstract symbol of mortality and became an anatomically individualized human structure. The medieval skeleton had been primarily iconographic; the Vesalian skeleton became osteological. The standing skeleton is not merely an anatomical diagram translated into three dimensions. Its upright posture, carefully arranged limbs, and placement within a landscape create a contemplative and almost theatrical presence. The figure appears to occupy a moment between anatomical demonstration and moral reflection. Its expressive stillness suggests that the skeleton has not ceased to function as a *memento mori*; instead, mortality is now conveyed through a body whose structure and posture are more fully imagined (Fig. 2A). The Vesalian skull illustrations also demonstrate greater anatomical specificity in the craniofacial region. The relationship between the cranial vault, facial skeleton, orbit, teeth, and mandible is presented with a degree of structural clarity that strengthens the impression of a particular human body, although it should not be understood as portrait-like individuality (Fig. 2B).

This transformation reflected the epistemological shift of the Renaissance itself. Medieval *memento mori* traditions emphasized bodily corruption as moral truth. Renaissance anatomy emphasized bodily organization as scientific truth [10]. Observation gradually replaced allegory as the principal method for understanding the body.

Vesalius should therefore be understood not as the beginning of this transformation, but as one of its most consequential crystallizations. In the *Fabrica*, anatomical observation, artistic design, and the expressive presentation of the skeleton were brought together with an unprecedented degree of coherence.

www.kci.go.kr

Table 1. Comparison of medieval and Vesalian skeletal representation

Dimension	Many medieval examples	Vesalian examples
Primary function	Predominantly moral, devotional, or funerary; often symbolic	Anatomical demonstration integrated with moral and visual reflection
Skeletal representation	Variable; may depict decomposing bodies, symbolic skeletons, or abbreviated anatomy	Greater osteological specificity and structural coherence
Articulation	Often subordinate to symbolic or narrative purpose	More explicit articulation and bodily organization
Visual presence	Frequently emblematic or allegorical	More strongly person-like, spatially situated, and physically plausible
Identity	Generally collective or typological	Greater anatomical specificity without portrait-like individuality
Emphasis	Mortality, moral warning, and social equality in death	Anatomy, embodiment, mortality, and the expressive capacity of the skeleton

THE TRANSFORMATION OF *MEMENTO MORI*

Despite these changes, Renaissance anatomy did not eliminate the *memento mori* tradition. Vesalius' skeletons continued to evoke mortality, but they did so through anatomical contemplation rather than grotesque decomposition (Table 1).

The Renaissance therefore transformed rather than abolished the visual culture of death. Mortality remained central, yet the body became increasingly knowable through scientific investigation [8,10]. The skeleton evolved from a generalized emblem of death into a structurally coherent representation of the human individual.

This transformation is particularly evident in craniofacial representation. Medieval skulls were often schematic and generalized, whereas Vesalian illustrations displayed increasingly accurate orbital depth, mandibular contour, dental relationships, and cranial proportion [13]. Although the face disappeared in death imagery, craniofacial individuality paradoxically became more visible through anatomical precision.

CONCLUSION

The medieval skeleton was not exclusively iconographic, nor was the Vesalian skeleton exclusively osteological. The distinction is better understood as a difference in emphasis: Vesalian representation gave greater prominence to anatomical structure and bodily coherence while retaining the symbolic and moral significance of the skeleton.

The transition from medieval *danse macabre* imagery to Vesalian anatomy represents more than an artistic development. It reflects a fundamental transformation in how the human body was understood visually and intellectually. The medieval examples should not be treated as imperfect versions of the later anatomical skeleton. A transi cadaver, a symbolic skeleton, and a Vesalian osteological figure belong to different representational categories. Their differences reflect not only changing anatomical knowledge but also different artistic, devotional, funerary, and epistemological purposes.

Medieval skeletal imagery emphasized universal mortality through symbolic and frequently anatomically inconsistent representations [2,5]. By contrast, Renaissance anatomy, culminating in Vesalius' *Fabrica*, transformed the skeleton into an individualized anatomical structure grounded in empirical observation [12,13].

Renaissance anatomy therefore did not destroy the *memento mori* tradition. Instead, it deepened it by replacing generalized visions of decay with anatomically coherent meditations on human structure, individuality, and mortality.

REFERENCES

1. Ariès P. The hour of our death. New York: Knopf; 1981.
2. Binski P. Medieval death: ritual and representation. Ithaca: Cornell University Press; 1996.

www.kci.go.kr

3. Carmichael A. Plague and the poor in Renaissance Florence. Cambridge: Cambridge University Press; 1986.
4. Cohen K. Metamorphosis of a death symbol: the transi tomb in the late Middle Ages and the Renaissance. Berkeley: University of California Press; 1973.
5. Gertsman E. The dance of death in the Middle Ages: image, text, performance. Turnhout: Brepols; 2010.
6. Panofsky E. Tomb sculpture: four lectures on its changing aspects from ancient Egypt to Bernini. New York: Harry N Abrams; 1964.
7. Mâle E. Religious art in France: the late Middle Ages. Princeton: Princeton University Press; 1986.
8. Kemp M. The science of art: optical themes in western art from Brunelleschi to Seurat. New Haven: Yale University Press; 1992.
9. Park K. Secrets of women: gender, generation, and the origins of human dissection. New York: Zone Books; 2006.
10. Sawday J. The body emblazoned: dissection and the human body in Renaissance culture. London: Routledge; 1995.
11. Vesalius A. De humani corporis fabrica libri septem. Basel: Johannes Oporinus; 1543.
12. O'Malley CD. Andreas Vesalius of Brussels, 1514-1564. Berkeley: University of California Press; 1964.
13. Saunders JB, O'Malley CD. The illustrations from the works of Andreas Vesalius of Brussels. New York: Dover Publications; 1973.
14. Holbein H. The dance of death. London: George Bell and Sons; 1902.
15. Barasch M. Gestures of despair in medieval and early Renaissance art. New York: New York University Press; 1976.
16. da Vinci L. Leonardo on the human body. New York: Dover Publications; 1983.
17. Elkins J. Pictures of the body: pain and metamorphosis. Stanford: Stanford University Press; 1999.
18. Talvacchia B. Taking positions: on the erotic in Renaissance culture. Princeton: Princeton University Press; 1999.

www.kci.go.kr